سوال ۶:

نوع بافت را تشخیص دهید؟

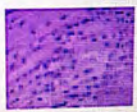

پاسخ شما:

غضروف فیبری

پاسخ صحیح سوال:

fibrous cartilage

Scanned with CamScanner

Scanned with CamScanner

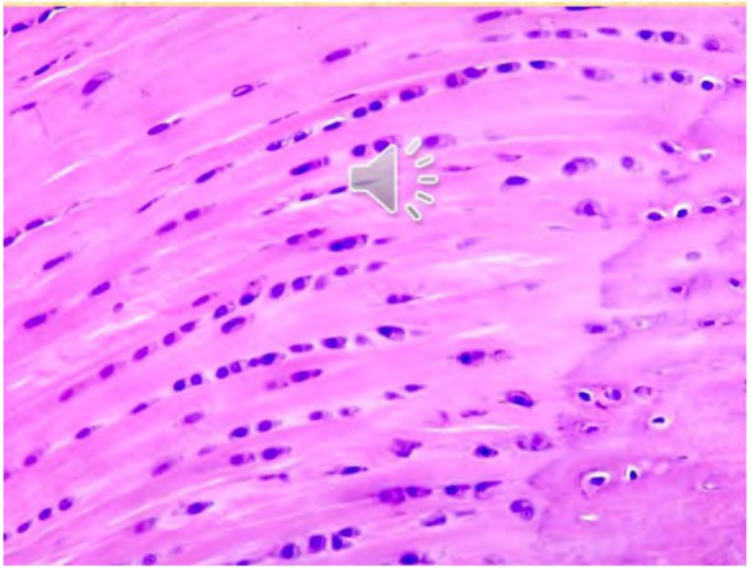

Scanned with CamScanner

Scanned with CamScanner

سوال 2:

نوک فلش شماره های1 و 2 را نامگذاری نمایید؟

پاسخ شما:

isogenous group 1
perichondrium 2

پاسخ صحیح سوال:

isogenous gmap

perichondrium

Scanned with CamScanner

Scanned with CamScanner

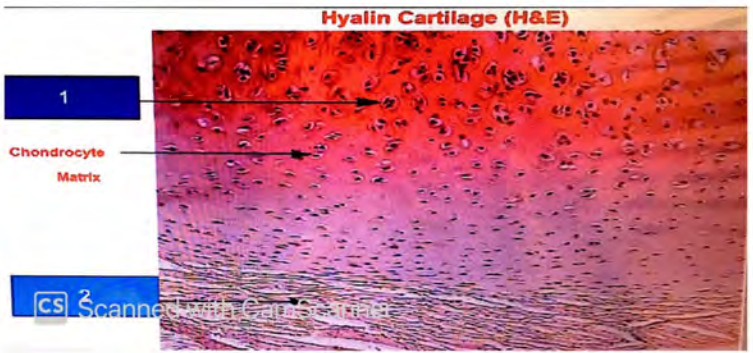

Scanned with CamScanner

Scanned with CamScanner

سوال 3:

نوع بافت را تشخیص دهید؟

پاسخ شما:

l endochondrial ossification in hyalin cartilage

پاسخ صحیح سوال:

endochondrial ossification

Scanned with CamScanner

Scanned with CamScanner

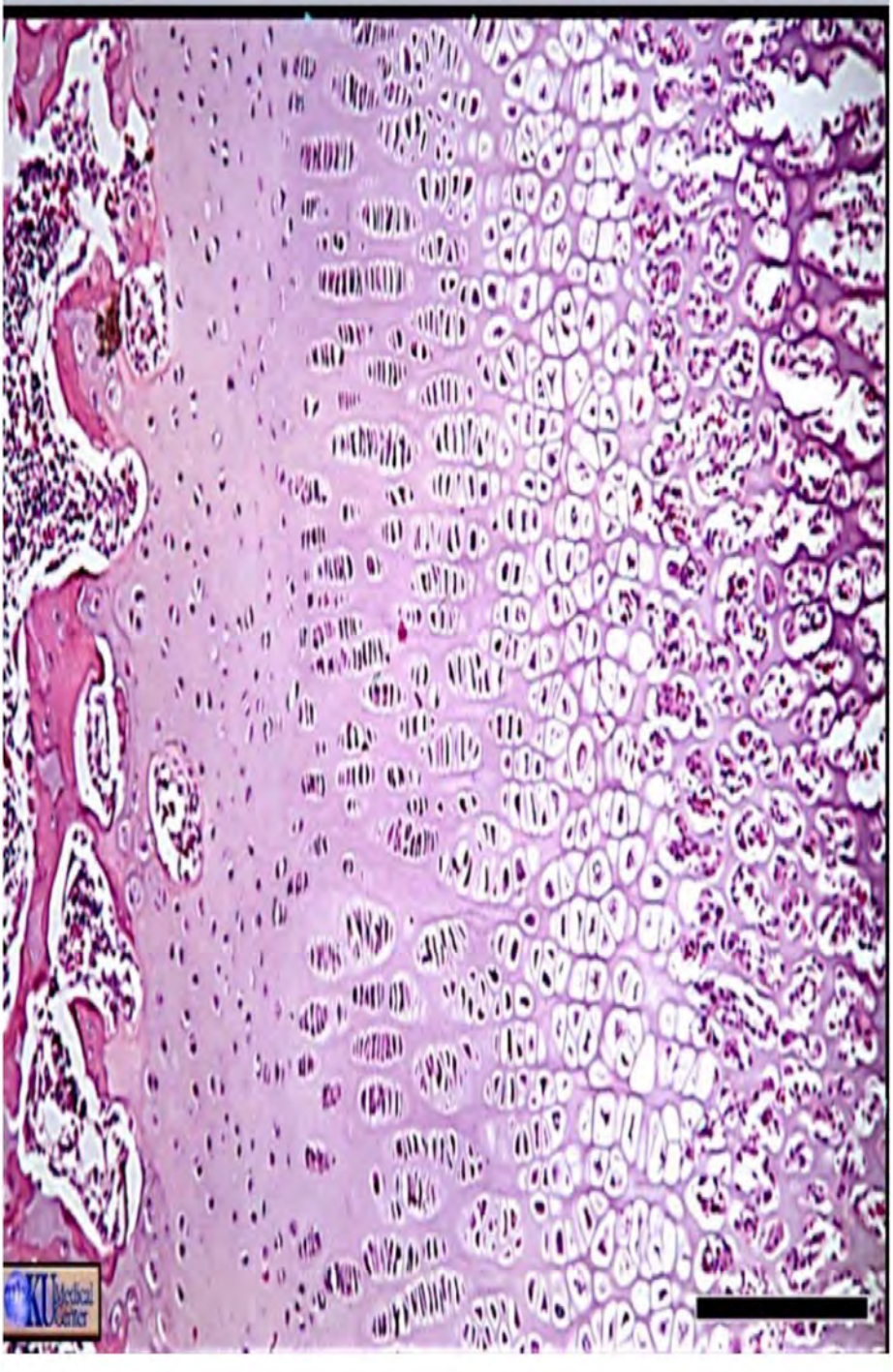

Scanned with CamScanner

Scanned with CamScanner

سوال 4:

نوک فلش شماره های1 و 2 را نامگذاری نمایید؟

پاسخ شما:

1 کانال هاورس

2 کانال ولکمن

پاسخ صحیح سوال:

haver sian canal

volkman canal

Scanned with CamScanner

Scanned with CamScanner

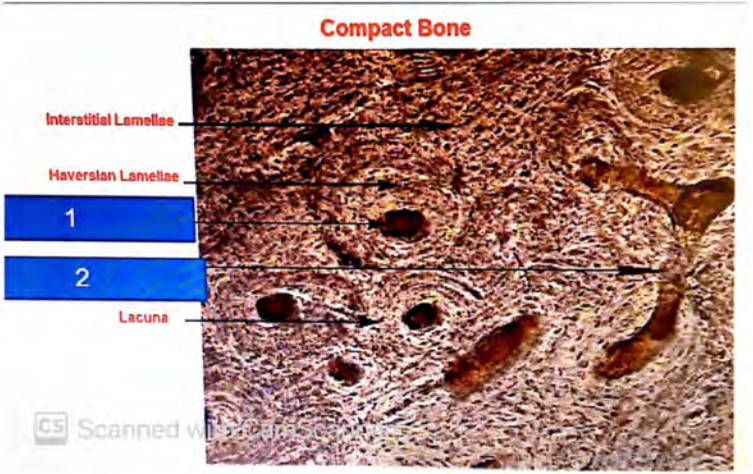

Scanned with CamScanner

Scanned with CamScanner

سوال 5:

نوع بافت را تشخیص دهید؟

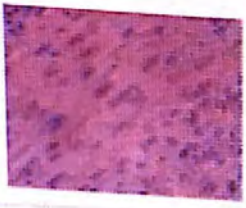

پاسخ شما:

ماهیچه صاف smooth

پاسخ صحیح سوال:

smooth muscle

Scanned with CamScanner

Scanned with CamScanner

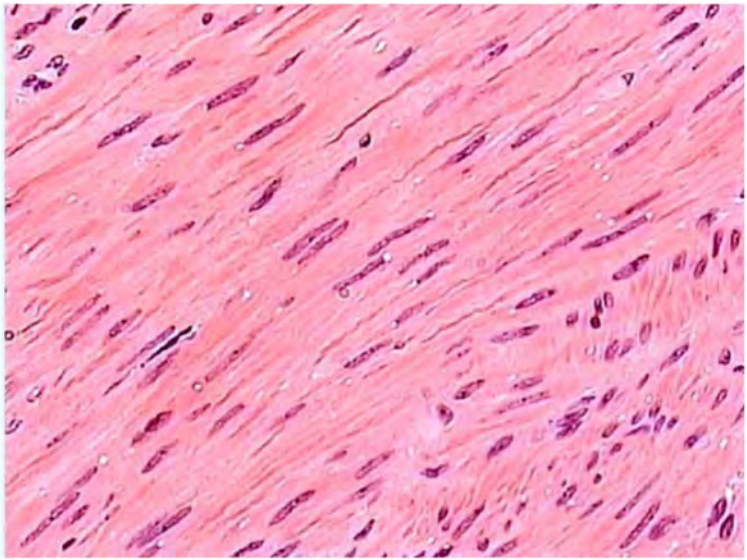

Scanned with CamScanner

Scanned with CamScanner

سوال 6:

نوک فلش شماره 1 را نامگذاری نمایید؟

پاسخ شما:

perimysium

پاسخ صحیح سوال:

perimysium

Scanned with CamScanner

Scanned with CamScanner

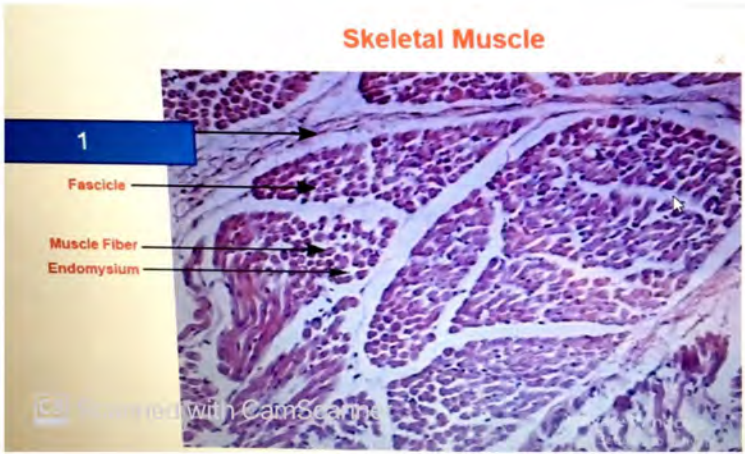

Scanned with CamScanner

Scanned with CamScanner

سوال 7:

چه نوع سلولی است؟

پاسخ شما:

نوتروفیل

پاسخ صحیح سوال

neutrophil

Scanned with CamScanner

Scanned with CamScanner

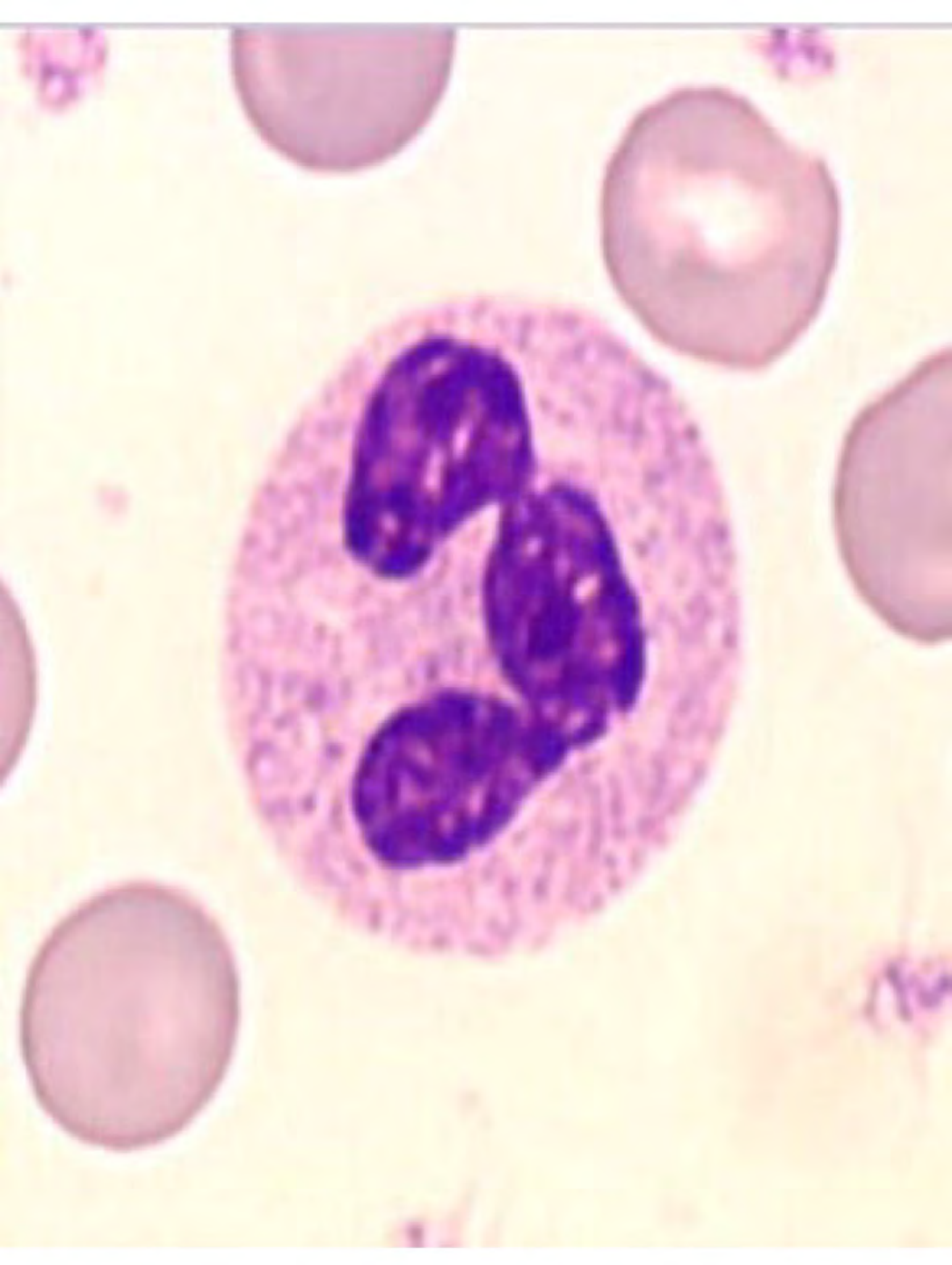

Scanned with CamScanner

Scanned with CamScanner

سوال 8:

نوع بافت را تشخیص دهید؟

پاسخ شما:

bone marrow

پاسخ صحیح سوال:

bone marrow

Scanned with CamScanner

Scanned with CamScanner

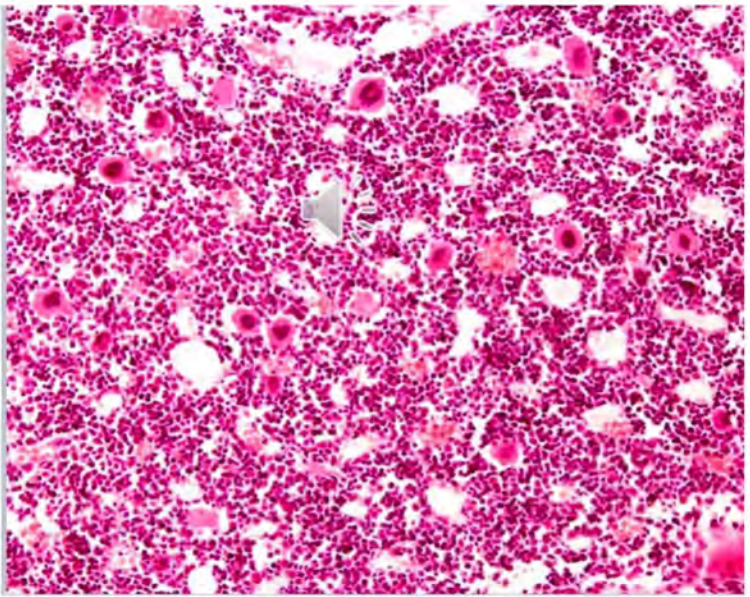

Scanned with CamScanner

Scanned with CamScanner

سوال 9:

نوع اپیتلیوم را تشخیص دهید؟

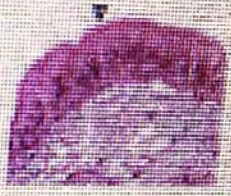

پاسخ شما:

مطبق کاذب psoudostratified

پاسخ صحیح سوال

pseudostratified columnar epithelium

Scanned with CamScanner

Scanned with CamScanner

Scanned with CamScanner

Scanned with CamScanner

سوال 10:

نوع اپیتلیوم را تشخیص دهید؟

پاسخ شما:

simple columnar استوانه ای یک لایه

پاسخ صحیح سوال:

simple columnar epithlium

Scanned with CamScanner

Scanned with CamScanner

Scanned with CamScanner

Scanned with CamScanner

سوال 11:

نوع بافت را تشخیص دهید؟

پاسخ شما:

بافت چربی adipose

پاسخ صحیح سوال:

adipose tissue

Scanned with CamScanner

Scanned with CamScanner

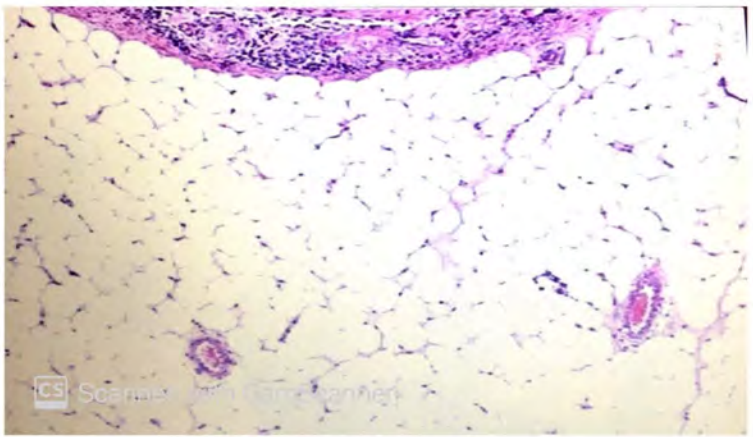

Scanned with CamScanner

Scanned with CamScanner

سوال 12:

نوک فلش شماره 1 را نامگذاری نمایید؟

پاسخ شما:

reticular fiber

پاسخ صحیح سوال

riticular fiber

Scanned with CamScanner

Scanned with CamScanner

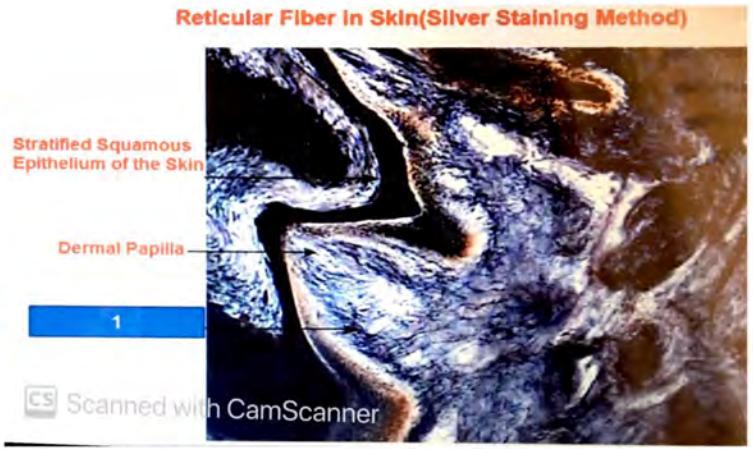

Scanned with CamScanner

Scanned with CamScanner

سوال 13:

نوک فلش شماره های1 و 2 را نامگذاری نمایید؟

پاسخ شما:

basophile 1
acidophile 2

پاسخ صحیح سوال:

basophil
acidophil

Scanned with CamScanner

Scanned with CamScanner

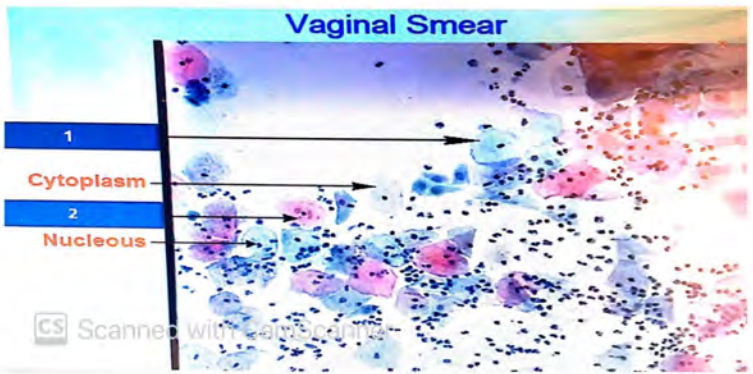

Scanned with CamScanner

Scanned with CamScanner